



*For best printing results please use Chrome or IE.
Owner's Copy

PennHIP Report

Referring Veterinarian: Dr John Calhoun
Email: technician@idahovethospital.com

Clinic Name: Idaho Veterinary Hospital
Clinic Address: 1420 Midland Blvd.
Nampa, ID 83651
Phone: (208) 466-4614
Fax: (208) 466-1375

Patient Information

Client: Charters, Cathy
Patient Name: Dazzle
Reg. Name: Classy Aussie's Dazzling Beauty
PennHIP Num: 126166
Species: Canine
Date of Birth: 15 Jan 2017
Sex: Female
Date of Study: 17 Jan 2019
Date of Report: 18 Jan 2019

Tattoo Num:
Patient ID: 32791-50
Registration Num: DN48287501
Microchip Num: 932002000545116
Breed: AUSTRALIAN SHEPHERD
Age: 24 months
Weight: 62 lbs/28.1 kgs
Date Submitted: 17 Jan 2019

Findings

Distraction Index (DI): Right DI = 0.33, Left DI = 0.30.
Osteoarthritis (OA): No radiographic evidence of OA for either hip.
Cavitation/Other Findings: No cavitation present.

Interpretation

Distraction Index (DI): The laxity ranking is based on the hip with the greater laxity (larger DI). In this case the DI used is 0.33.

OA Risk Category: The DI is between 0.31 and 0.49. This patient is at mild risk for hip OA.

Distraction Index Chart:



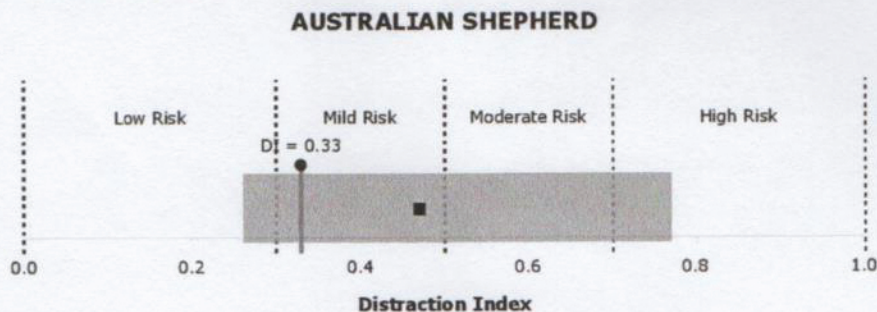

BREED STATISTICS: This interpretation is based on a cross-section of 1366 canine patients of the AUSTRALIAN SHEPHERD breed in the AIS PennHIP database. The gray strip represents the central 90% range of DIs (0.26 - 0.77) for the breed. The breed average DI is 0.47 (solid square). The patient DI is the solid circle (0.33).

SUMMARY: The degree of laxity (DI = 0.33) falls within the central 90% range of DIs for the breed. This amount of hip laxity places the hip at a mild risk to develop hip OA. No radiographic evidence of OA for either hip.