

image 1
2/5/20 01:50:54

Trust
Charters, Deen and Cathy
1/17/19



*For best printing results please use Chrome or IE.
Owner's Copy

PennHIP Report

Referring Veterinarian: Dr John Calhoun	Clinic Name: Idaho Veterinary Hospital
Email: technician@idahovethospital.com	Clinic Address: 1420 Midland Blvd. Nampa, ID 83651
	Phone: (208) 466-4614
	Fax: (208) 466-1375

Patient Information

Client: Charters, Deen and Cathy	Tattoo Num:
Patient Name: Trust	Patient ID: 32791-56
Reg. Name: Classy Aussies My Trust Is In You	Registration Num: DN56312603
PennHIP Num: 138913	Microchip Num: 956000010756734
Species: Canine	Breed: AUSTRALIAN SHEPHERD
Date of Birth: 17 Jan 2019	Age: 12 months
Sex: Male	Weight: 49 lbs/22.2 kgs
Date of Study: 23 Jan 2020	Date Submitted: 30 Jan 2020
Date of Report: 02 Feb 2020	

Findings

Distraction Index (DI): Right DI = 0.26, Left DI = 0.25.
 Osteoarthritis (OA): **No radiographic evidence of OA for either hip.**
 Cavitation/Other Findings: No cavitation present.

Interpretation

Distraction Index (DI): The laxity ranking is based on the hip with the greater laxity (larger DI). In this case the DI used is 0.26.
 OA Risk Category: The DI is less than or equal to 0.30. This patient is at minimal risk for hip OA.
 Distraction Index Chart:



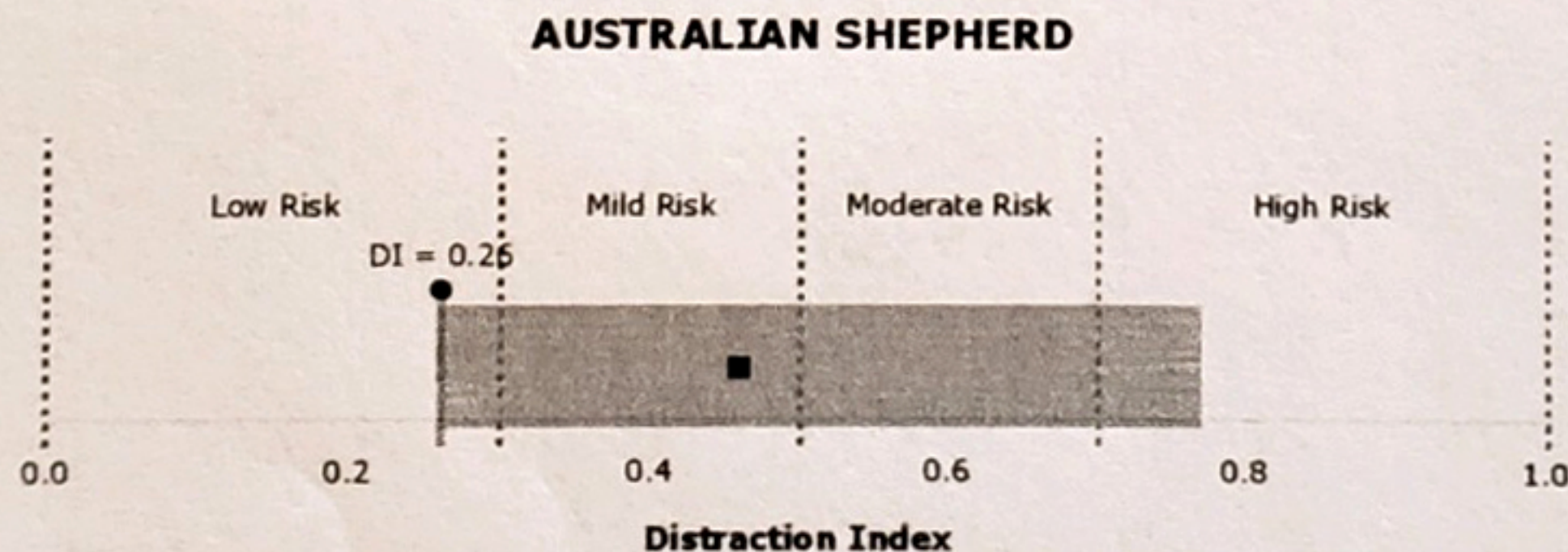

BREED STATISTICS: This interpretation is based on a cross-section of 1460 canine patients of the AUSTRALIAN SHEPHERD breed in the AIS PennHIP database. The gray strip represents the central 90% range of DIs (0.26 - 0.77) for the breed. The breed average DI is 0.46 (solid square). The patient DI is the solid circle (0.26).

SUMMARY: The degree of laxity (DI = 0.26) ranks the hip within the tightest 5% of DIs for the breed. This amount of hip laxity places the hip at a minimal risk to develop hip OA. **No radiographic evidence of OA for either hip.**

ED/HD Number: Microchip Id: 956000010756734